

This Page Is Inserted by IFW Operations  
and is not a part of the Official Record

## **BEST AVAILABLE IMAGES**

Defective images within this document are accurate representations of the original documents submitted by the applicant.

Defects in the images may include (but are not limited to):

- BLACK BORDERS
- TEXT CUT OFF AT TOP, BOTTOM OR SIDES
- FADED TEXT
- ILLEGIBLE TEXT
- SKEWED/SLANTED IMAGES
- COLORED PHOTOS
- BLACK OR VERY BLACK AND WHITE DARK PHOTOS
- GRAY SCALE DOCUMENTS

**IMAGES ARE BEST AVAILABLE COPY.**

**As rescanning documents *will not* correct images,  
please do not report the images to the  
Problem Image Mailbox.**

Zapfe, Adam  
ID: Demo1101  
76yr 72In 157lb  
Male Caucasian  
Med:  
Location:  
Room:  
Comment:

09/18/01 17:21

# CARDIOVISE DEC REPORT

Vent rate: 40 BPM  
PR Int: 178 ms  
QRS dur: 78 ms  
QT/QTc: 394/323 ms  
P-QRS-T axes:  
Reviewed by:

## ABNORMAL ECG-

NORMAL SINUS RHYTHM

◯ MEDIUM ANTERIOR NON-ACUTE INFARCT

◯ STRONG EVIDENCE OF LEFT VENTRICULAR HYPERTROPHY

◯ S3, S4 DETECTED

UNCONFIRMED REPORT



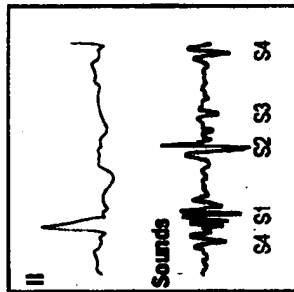

101

Figure 1

102

Evidence of LVH

Minimal Moderate Strong



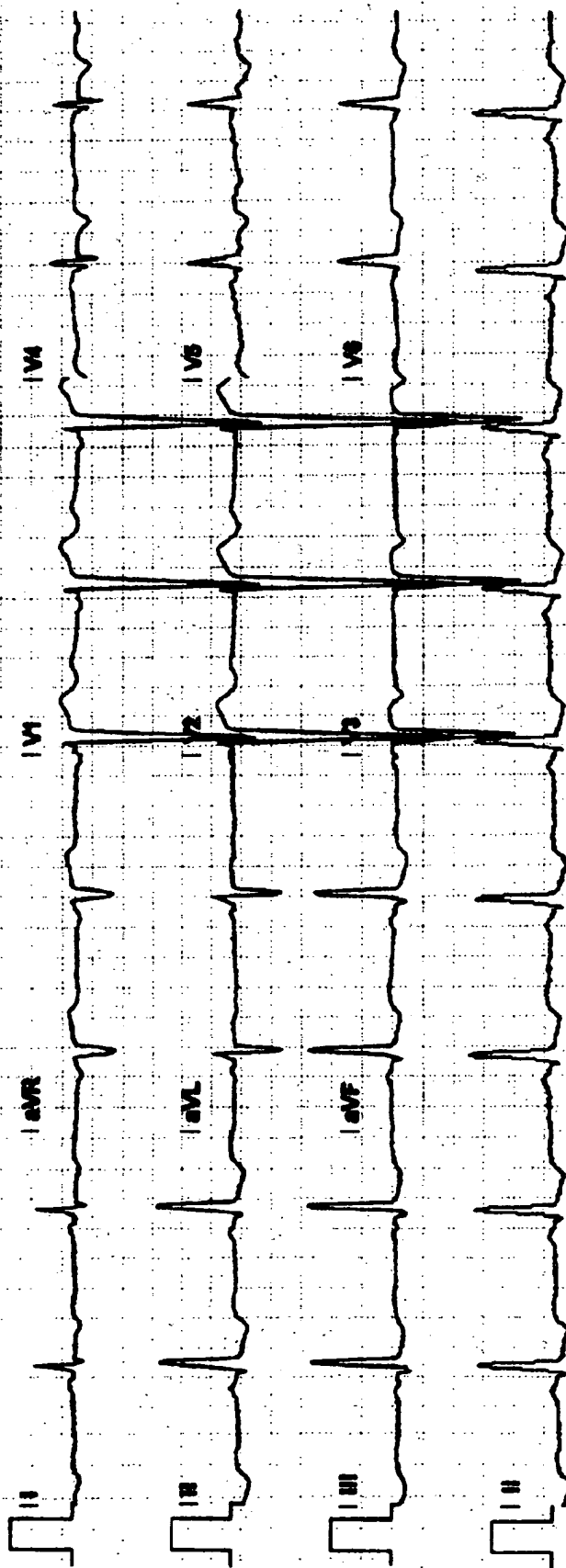

Sounds



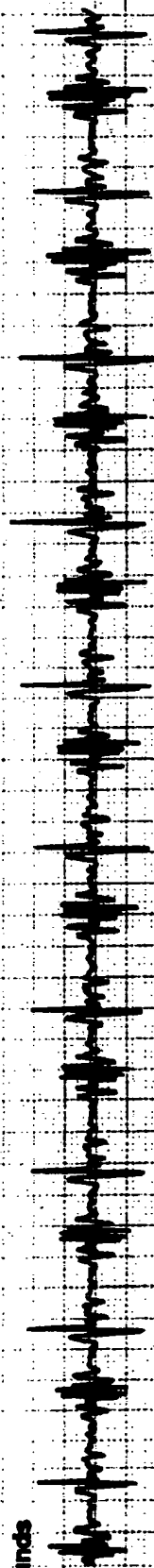

150Hz 0.3 0.09.97 CV 3.1.25

# The ECG

## (electrical activity)



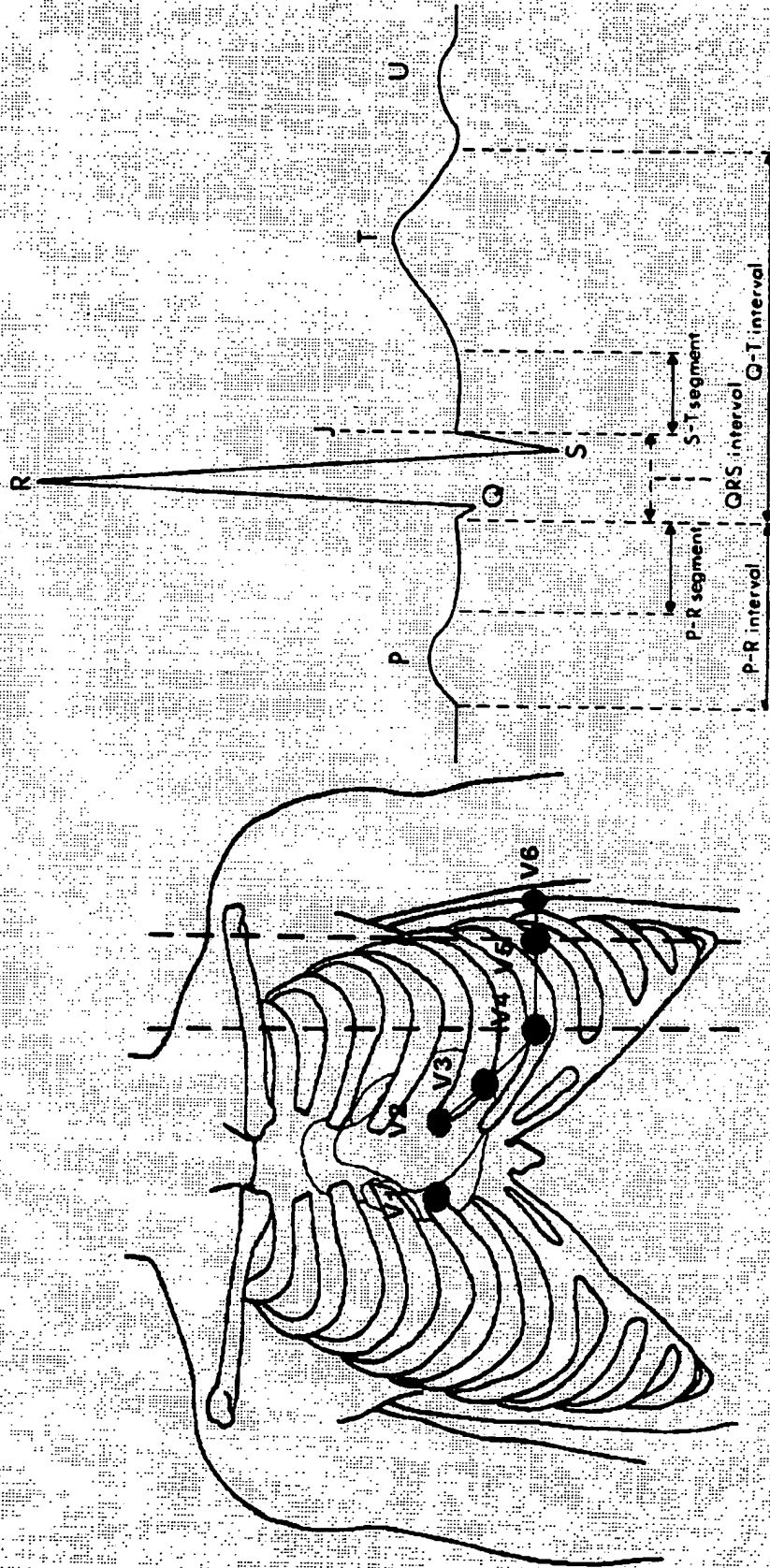

Inovis Medical, Inc.

BSP 04/23/02

Figure 2

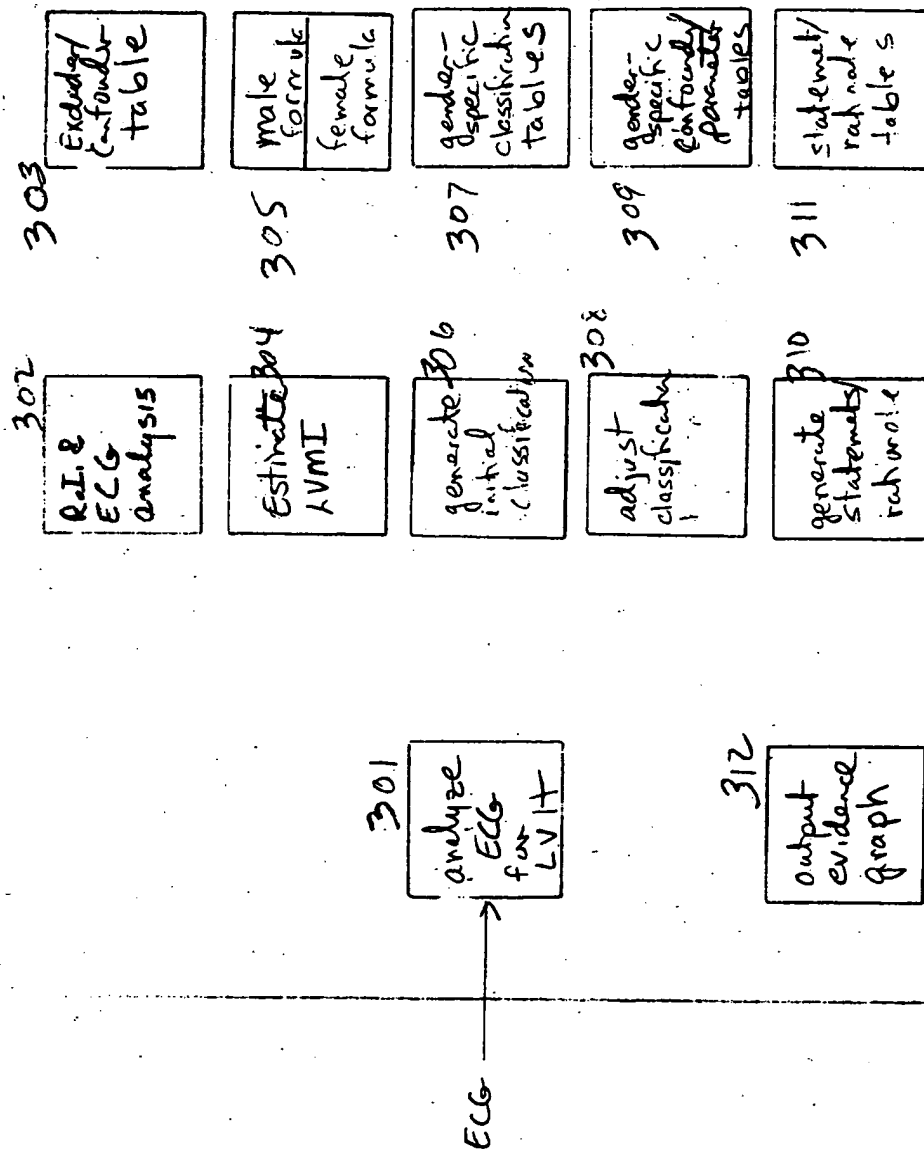

Fig 3

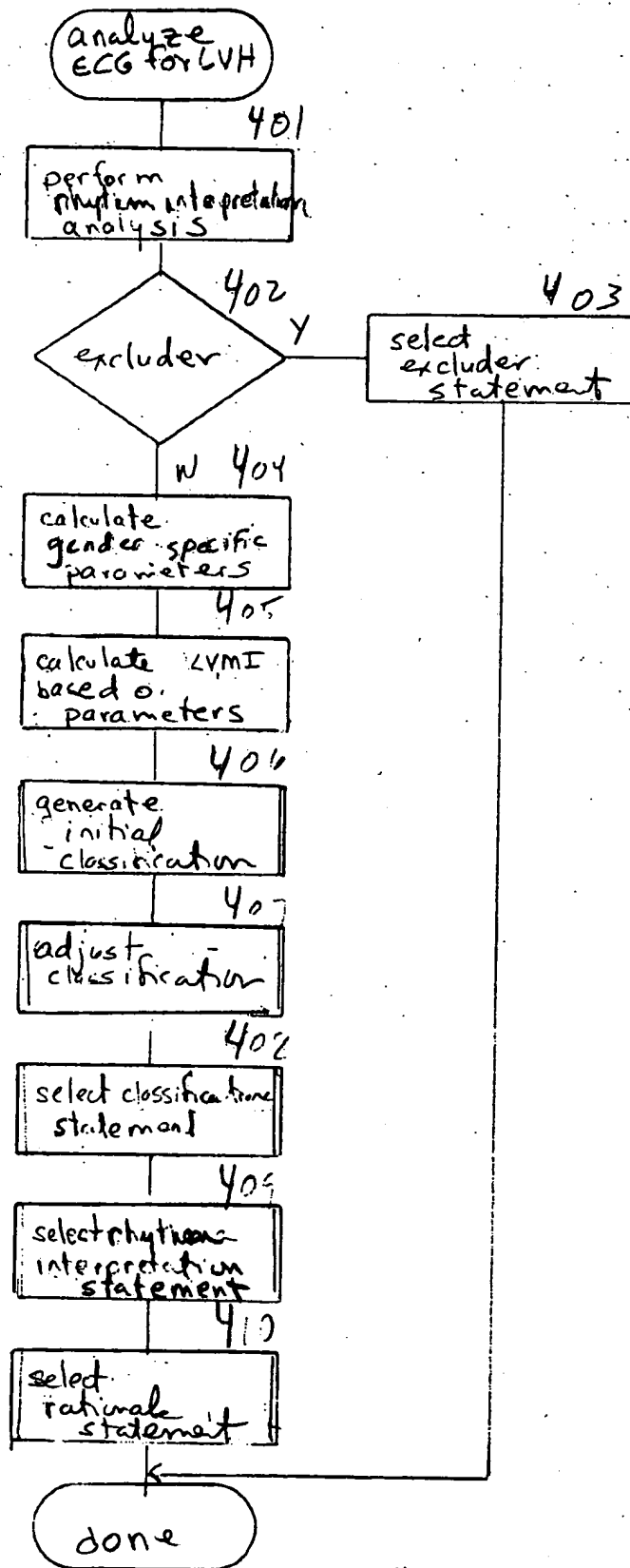

Fig 4

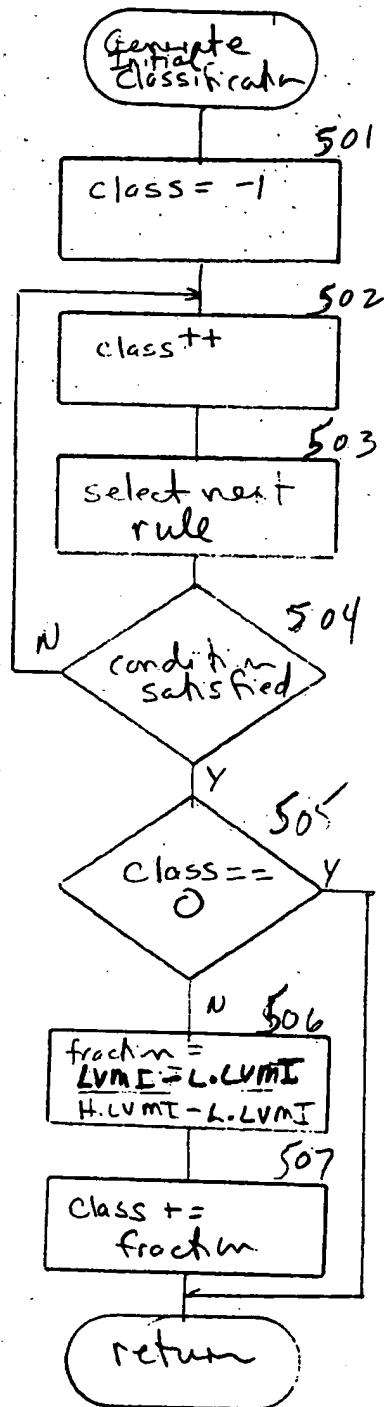

Fig 5

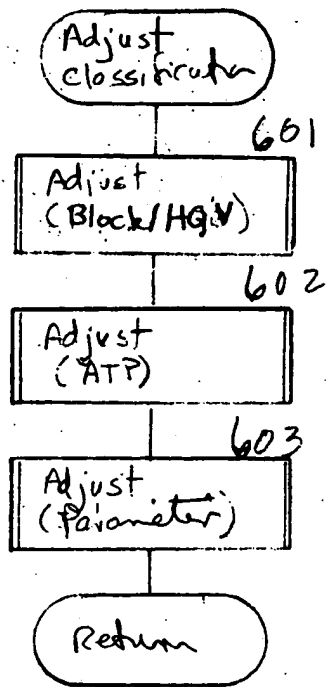

Fig 6

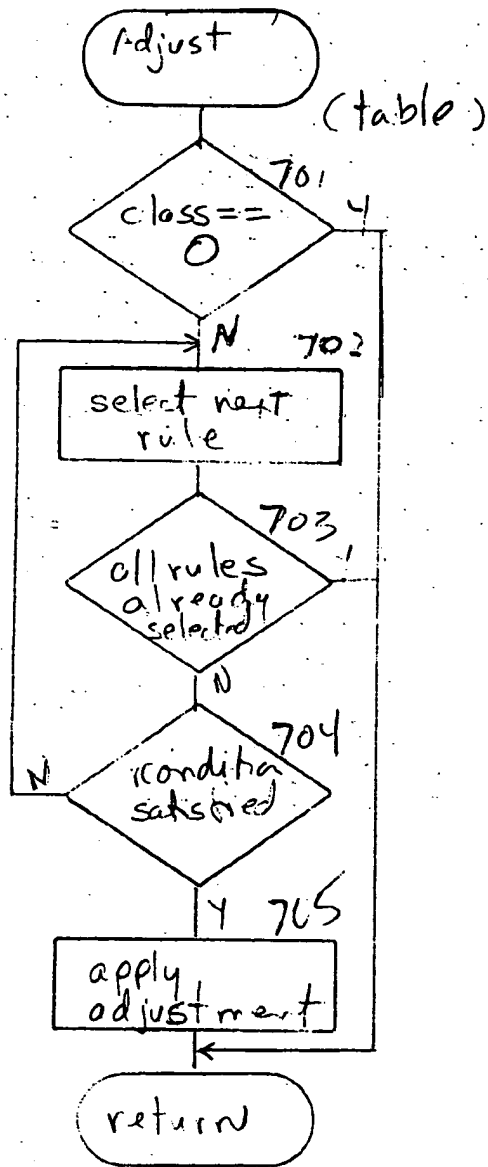

Fig 7



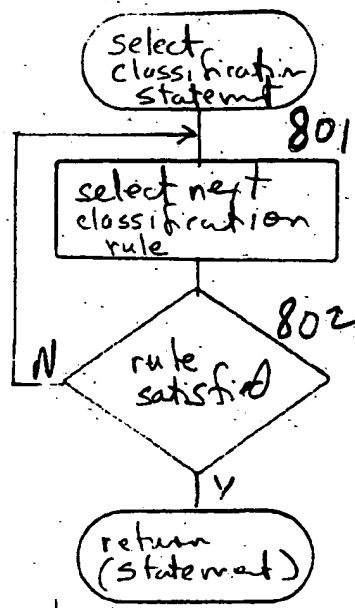

Fig 8

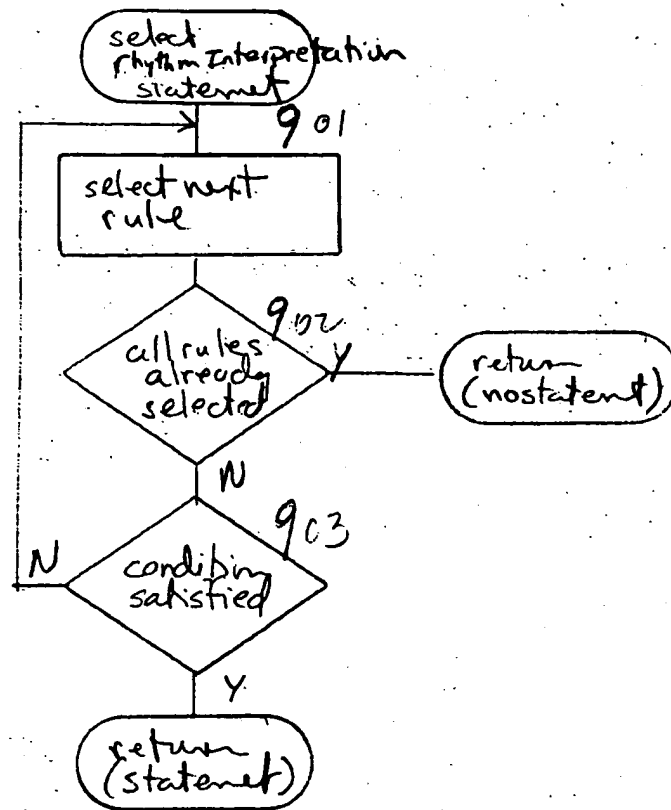

Fig 9

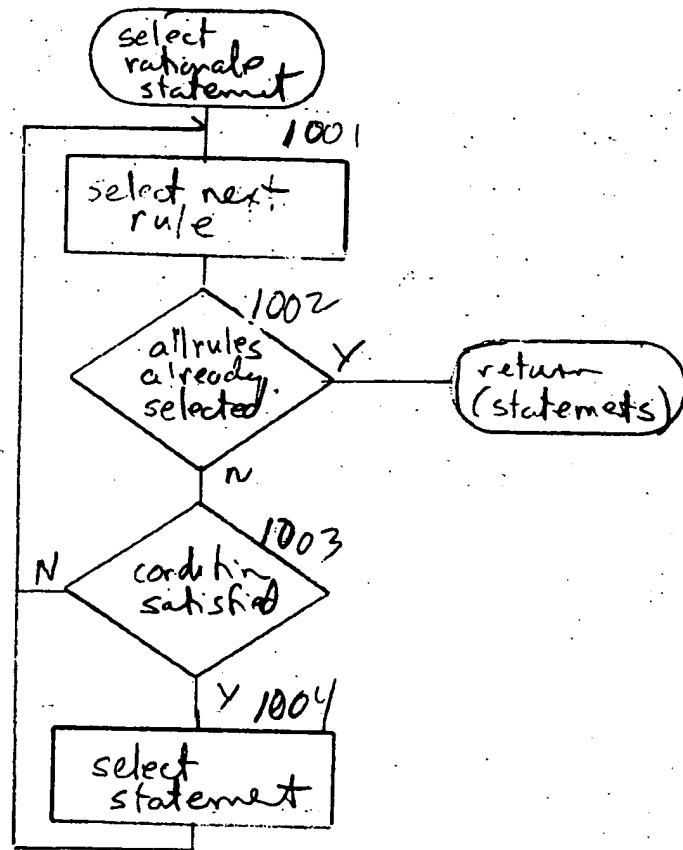

Fig 10

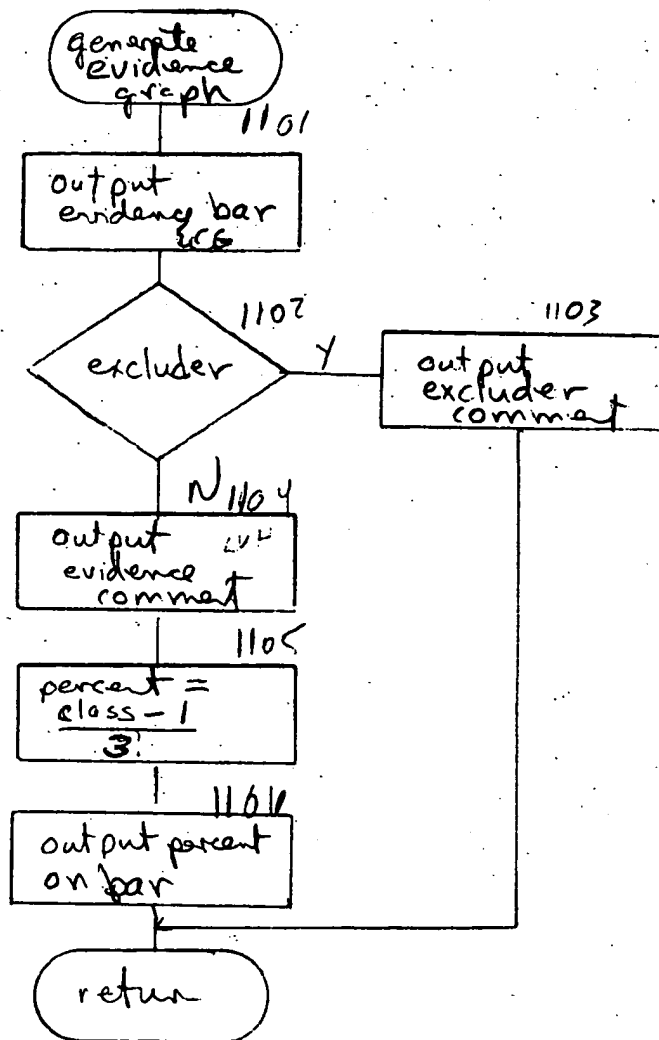

Fig 17